



THE AGA KHAN UNIVERSITY

eCommons@AKU

Medical College Documents

Medical College, Pakistan

June 2018

The H Syndrome: A Genodermatosis

Sohaib Bhatti

Asma Jamil

Samrah Hasan Siddiqui

Uzair Yaqoob

Luqman Naseer Virk

See next page for additional authors

Follow this and additional works at: https://ecommons.aku.edu/pakistan_fhs_mc_mc



Part of the [Internal Medicine Commons](#)

Recommended Citation

Bhatti, S., Jamil, A., Siddiqui, S. H., Yaqoob, U., Virk, L. N., Bhatti, A. (2018). The H Syndrome: A Genodermatosis. *Cureus*, 10(6), 1-5.

Available at: https://ecommons.aku.edu/pakistan_fhs_mc_mc/99

Authors

Sohaib Bhatti, Asma Jamil, Samrah Hasan Siddiqui, Uzair Yaqoob, Luqman Naseer Virk, and Areesh Bhatti

The H Syndrome: A Genodermatosis

Shoaib Bhatti ¹, Asma Jamil ², Samrah Hasan Siddiqui ³, Uzair Yaqoob ⁴, Luqman Naseer Virk ³, Areesh Bhatti ⁵

1. Pediatrics, National Institute of Child Health, Karachi, PAK 2. Paediatric Medicine, National Institute of Child Health, Karachi, PAK 3. Medicine, Dow University of Health Sciences, Karachi, PAK 4. Surgery, Jinnah Postgraduate Medical Centre, Karachi, PAK 5. Medicine, Aga Khan University, Karachi, PAK

✉ **Corresponding author:** Uzair Yaqoob, ozair_91393@hotmail.com

Disclosures can be found in Additional Information at the end of the article

Abstract

H syndrome (histiocytosis lymph adenopathy plus syndrome) is an autosomal recessive disorder caused by mutations in the SLC29A3 gene, encoding the human equilibrative nucleoside transporter (hENT3), characterized by cutaneous hyperpigmentation and hypertrichosis, hepatosplenomegaly, hearing loss, heart anomalies, hypogonadism, low height, hyperglycemia/insulin-dependent diabetes mellitus, and hallux valgus/flexion contractures. Exophthalmos, malabsorption, renal anomalies, flexion contractions of interphalangeal joints and hallux valgus, and lytic bone lesions, as well as osteosclerosis, are also seen. If these are lacking, the constellation of additional findings should raise suspicion for H syndrome. As most of the patients reported to date with H syndrome are from traditional, low-income populations, where consanguinity is common, it is highly important to develop a cheap and affordable technique for a mutation analysis. Two siblings presented to us, diagnosed as having insulin-dependent diabetes mellitus (IDDM) since the age of eight years and progressive flexion contracture of the small joints for seven-eight years. On examination, both had short stature. One also had bilateral cervical lymphadenopathy. The female had the Tanner stage of B3P3A2 M0 and the male had the Tanner stage of prepuberty. Laboratory workup, including antinuclear antibodies, rheumatoid factor, erythrocyte sedimentation rate, thyroid profile, and Celiac serology were negative. Genetic studies confirmed the diagnosis of H syndrome.

Categories: Internal Medicine

Keywords: h syndrome, histiocytosis, lymphadenopathy, autoimmunity

Introduction

H syndrome (histiocytosis lymph adenopathy plus syndrome) is an autosomal recessive syndrome, which is caused by mutations in the SLC29A3 gene, encoding the human equilibrative nucleoside transporter (hENT3) [1]. H syndrome is a multisystemic disorder characterized by cutaneous hyperpigmentation, hypertrichosis, hepatosplenomegaly, hearing loss, heart anomalies, hypogonadism, low height (short stature), hyperglycemia/insulin-dependent diabetes mellitus (IDDM), and hallux valgus/flexion contractures [2-3].

Case Presentation

We describe two siblings from a Pakistani consanguineous family, 18-year-old female (ABC) and 15-year-old male (XYZ) diagnosed as having IDDM since the age of eight years, with progressive flexion contracture of the small joints of both hands and feet for seven to eight years. One female child of the family expired at the age of eight years with a similar complaint

Received 05/29/2018

Review began 06/06/2018

Review ended 06/06/2018

Published 06/08/2018

© Copyright 2018

Bhatti et al. This is an open access article distributed under the terms of the Creative Commons Attribution License CC-BY 3.0., which permits unrestricted use, distribution, and reproduction in any medium, provided the original author and source are credited.

How to cite this article

Bhatti S, Jamil A, Siddiqui S, et al. (June 08, 2018) The H Syndrome: A Genodermatosis. Cureus 10(6): e2763. DOI 10.7759/cureus.2763

of IDDM and joint contracture.

On examination, ABC had short stature with standard deviations (SDS) of -2.48 and a hyperpigmented skin lesion at the posterior medial aspect of both thighs without hypertrichosis. She had a Tanner stage of B3P3A2 M0. She also had a contracture of the proximal metacarpophalangeal joint of both hands and a contracture with plantar flexion of the metatarsophalangeal joints of the bilateral feet with restriction of both active and passive movement (Figure 1).



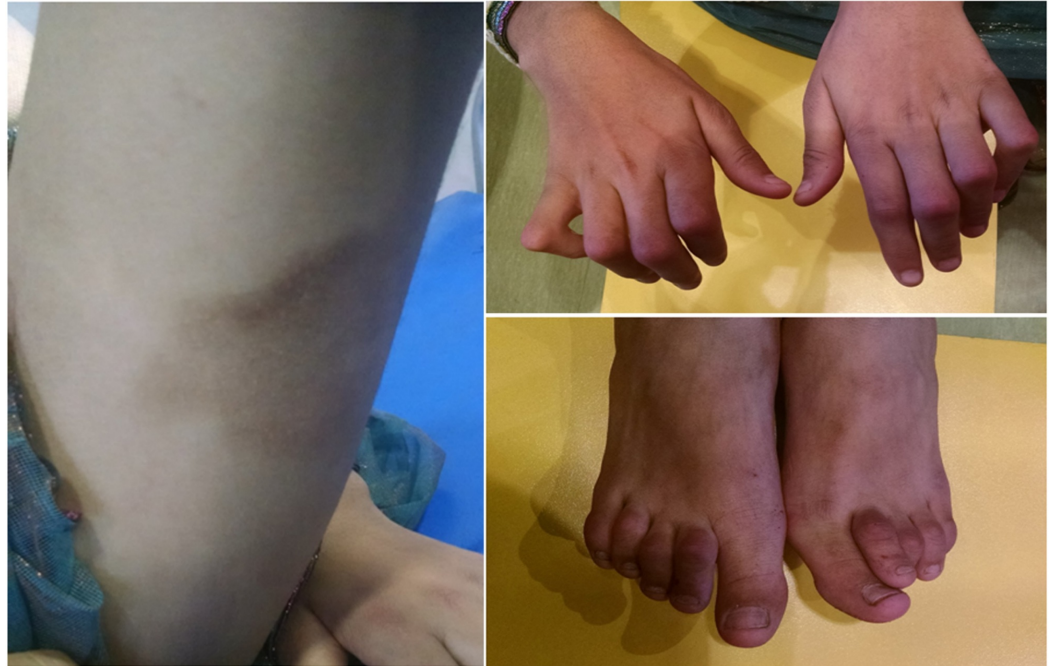

FIGURE 1: Dermatological manifestations and limb appearance of female child

On examination, XYZ also had short stature with SDS of -3.3. He had bilateral cervical lymphadenopathy and a Tanner stage of prepuberty. He had a similar contracture of the proximal metacarpophalangeal joints of both hands and a contracture with plantar flexion of the metatarsophalangeal joints of bilateral feet with restriction of both active and passive movement (Figure 2).



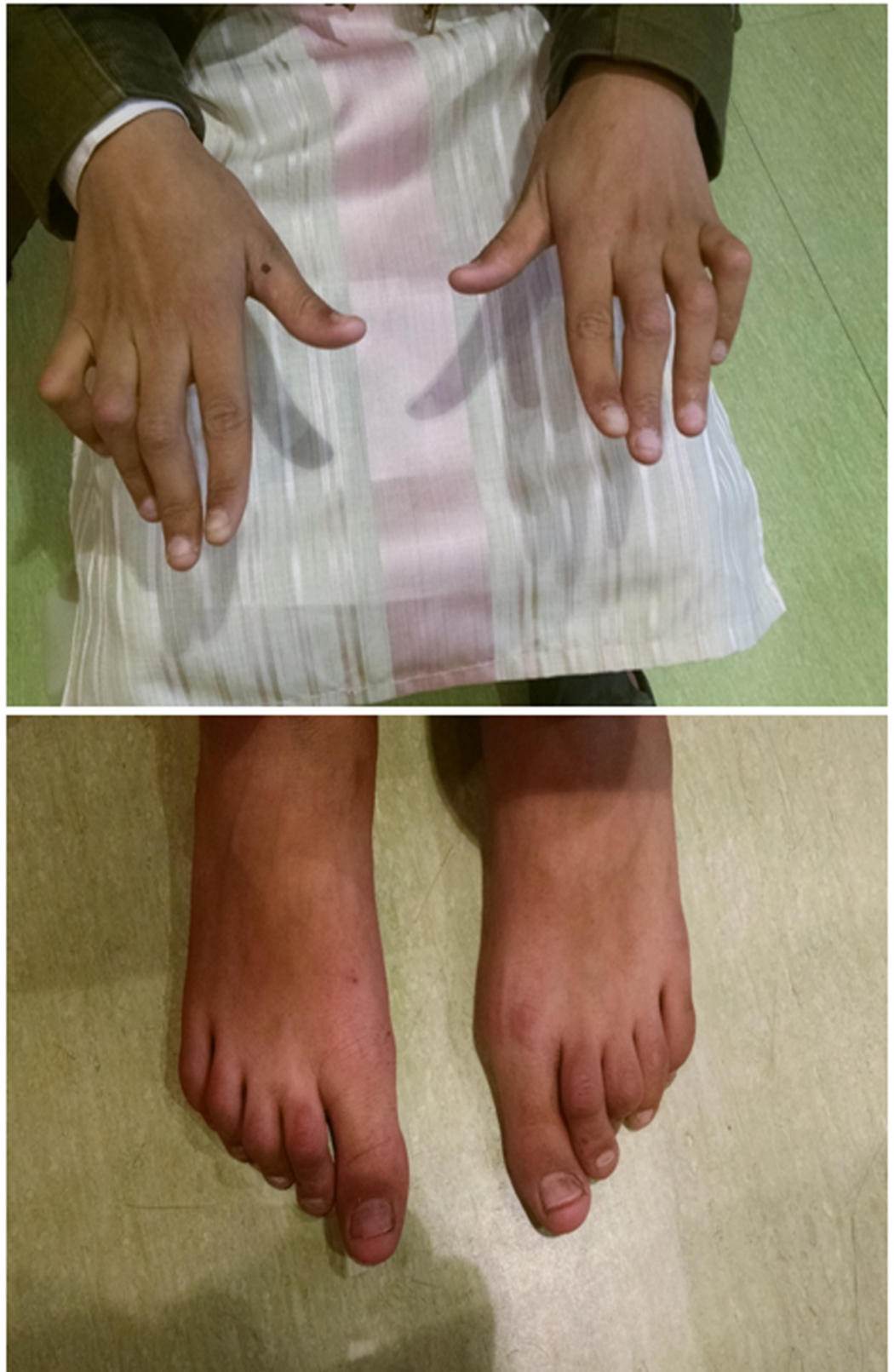

FIGURE 2: Limb manifestations of male child

In both siblings, there were no signs of inflammation and no large joint involvement. The laboratory workup of both siblings, including antinuclear antibodies (ANA), rheumatoid factor (RA factor), erythrocyte sedimentation rate (ESR), thyroid profile, and Celiac serology, were

negative. A genetic study for monogenic diabetes revealed a homozygous nonsense mutation in the SCL29A3 gene in both. A genetic study of both parents revealed a heterozygous mutation in the SCL29A3 gene. This result confirmed a genetic diagnosis of histiocytosis lymph adenopathy plus syndrome (also known as H syndrome). The patient left against medical advice before further workup and treatment.

Discussion

H syndrome is a rare, systemic, inherited histiocytosis with a prevalence of < 1/1000. To date, around 100 patients have been described in the world literature. H syndrome becomes clinically apparent during childhood, and cutaneous features are the most prevalent [4]. Sensorineural hearing loss is the second most common manifestation. Additional features include heart anomalies, hepatosplenomegaly, lymphadenopathy, insulin-dependent diabetes mellitus, hypogonadism, angiopathy, and genital masses. Exophthalmos (with normal thyroid function), malabsorption (due to pancreatic exocrine insufficiency), renal anomalies, flexion contractions of the interphalangeal joints and hallux valgus, and lytic bone lesions, as well as osteosclerosis, are also seen. Diagnosis is suspected by the pathognomonic cutaneous features. If these are lacking, the constellation of additional findings should raise suspicion for H syndrome. Diagnosis is confirmed by genetic screening for SLC29. Management is mainly supportive. Oral steroids may temporarily improve cutaneous changes. Early screening for sensorineural hearing loss and diabetes mellitus should be performed [4].

Conclusions

As most of the patients reported to date with H syndrome are from traditional, low-income populations, where consanguinity is common, it is highly important to develop a cheap and affordable technique for mutation analysis. Endocrine manifestations are a major constituent of H syndrome, but it is hardly reported in the endocrine literature published to date. Therefore, this case report is a very welcome contribution, as it emphasizes the importance of recognizing H syndrome among endocrinologists. IDDM, hypogonadism, and short stature, in association with cutaneous hyperpigmentation, hypertrichosis, hearing loss, or unexplained phalangeal contractures should alert endocrinologists to evaluate the possibility of H syndrome.

Additional Information

Disclosures

Human subjects: Consent was obtained by all participants in this study. National Institute of Child Health issued approval NA. **Conflicts of interest:** In compliance with the ICMJE uniform disclosure form, all authors declare the following: **Payment/services info:** All authors have declared that no financial support was received from any organization for the submitted work. **Financial relationships:** All authors have declared that they have no financial relationships at present or within the previous three years with any organizations that might have an interest in the submitted work. **Other relationships:** All authors have declared that there are no other relationships or activities that could appear to have influenced the submitted work.

References

1. Bakhchane A, Kindil Z, Charoute H, et al.: Compound heterozygous SLC29A3 mutation causes H syndrome in a Moroccan patient: a case report. *Curr Res Transl Med*. 2016, 64:65-68. [10.1016/j.retram.2016.01.008](https://doi.org/10.1016/j.retram.2016.01.008)
2. Molho-Pessach V, Zlotogorski A: Endocrine focus on H syndrome. *AACE Clin Case Rep*. 2016, 2:80-81. [10.4158/EP15824.CO](https://doi.org/10.4158/EP15824.CO)
3. Molho-Pessach V, Ramot Y, Camille F, et al.: H syndrome: the first 79 patients. *J Am Acad Dermatol*. 2014, 70:80-88. [10.1016/j.jaad.2013.09.019](https://doi.org/10.1016/j.jaad.2013.09.019)
4. Touitou I, Galeotti C, Rossi-Semerano L, Hentgen V, Píram M, Koné-Paut I: The expanding

spectrum of rare monogenic autoinflammatory diseases. *Orphanet J Rare Dis.* 2013, 8:162.
[10.1186/1750-1172-8-162](https://doi.org/10.1186/1750-1172-8-162)